

e-ISSN: 3023-6487

# JRMI

Journal of  
**Radiology** in **Medicine**

Volume: 1

Issue: 3

Year: 2024



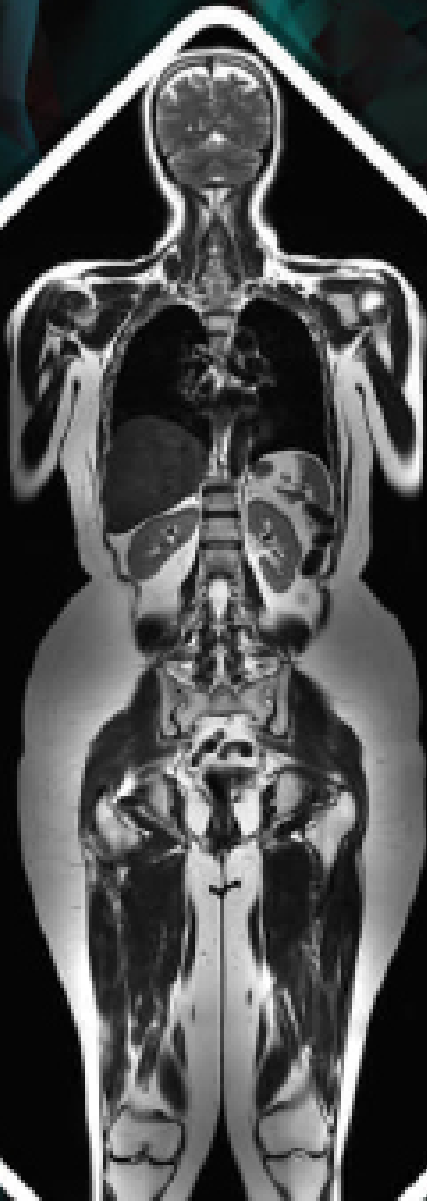

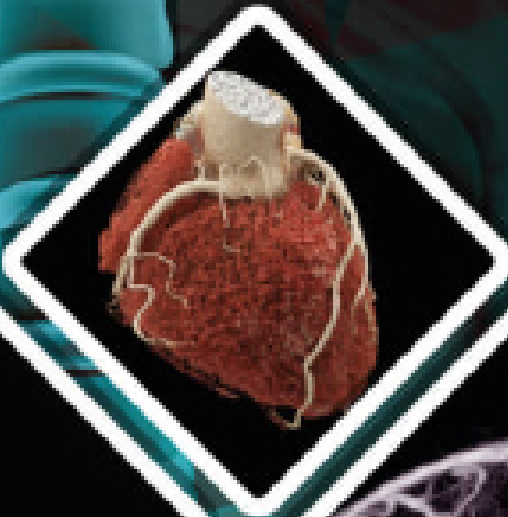

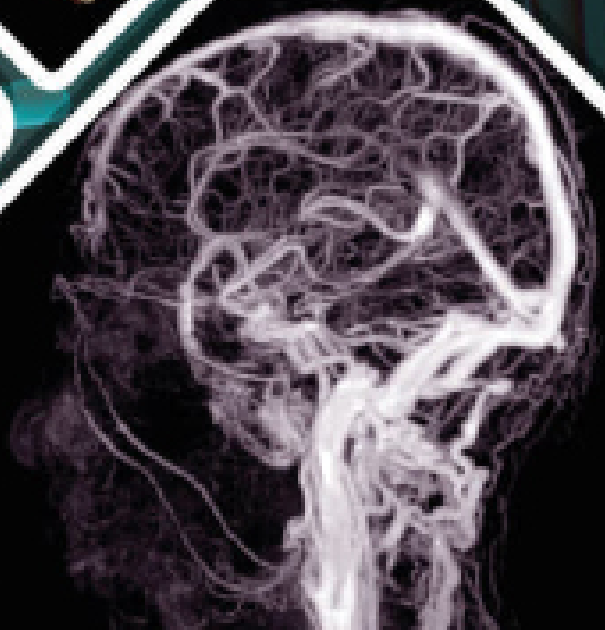

## EDITORS-IN-CHIEF

### **Assoc. Prof. Adnan ÖZDEMİR**

*Department of Radiology, Faculty of Medicine, Kırıkkale University, Kırıkkale, Türkiye*

### **Assoc. Prof. Mehmet Hamdi ŞAHAN**

*Department of Radiology, Faculty of Medicine, Gaziantep University, Gaziantep, Türkiye*

## EDITORIAL BOARD

### **Assoc. Prof. Ayşegül ALTUNKESER**

*Department of Radiology, Konya City Hospital, Konya, Türkiye*

### **Assoc. Prof. Çağrı DAMAR**

*Department of Pediatric Radiology, Ankara Bilkent City Hospital, Ankara, Türkiye*

### **Assoc. Prof. Feride KURAL RAHATLI**

*Department of Radiology, Ankara Bilkent City Hospital, Ankara, Türkiye*

### **Assoc. Prof. Hasan GÜNDOĞDU**

*Department of Radiology, Faculty of Medicine, Recep Tayyip Erdoğan University, Rize, Türkiye*

### **Assist. Prof. Melih AKŞAMOĞLU**

*Department of Radiology, Faculty of Medicine, Gaziantep University, Gaziantep, Türkiye*

### **Spec. Melih PEKCAN, MD**

*Department of Radiology, Dubai Hospital, Dubai, United Arab Emirates*

### **Assoc. Prof. Mustafa KAYA**

*Department of Radiology, Faculty of Medicine, Gazi University, Ankara, Türkiye*

### **Assoc. Prof. Pelin Zeynep BEKİN SARIKAYA**

*Department of Radiology, Faculty of Medicine, Kırıkkale University, Kırıkkale, Türkiye*

### **Assoc. Prof. Serdar ARSLAN**

*Department of Radiology, Faculty of Medicine, İstanbul University-Cerrahpaşa, İstanbul, Türkiye*

### **Prof. Veysel BURULDAY**

*Department of Radiology, Faculty of Medicine, İnönü University, Malatya, Türkiye*

### **Assist. Prof. Yunus YILMAZSOY**

*Department of Radiology, Faculty of Medicine, Bolu Abant İzzet Baysal University, Bolu, Türkiye*

## **ENGLISH LANGUAGE EDITOR**

---

**Assoc. Prof. Mehmet ZENGİN**

*Department of Pathology, Ankara Training and Research Hospital, University of Health Sciences, Ankara, Türkiye*

## **STATISTICS EDITOR**

---

**Assist. Prof. Emrah DOĞAN**

*Department of Radiology, Faculty of Medicine, Muğla Sıtkı Koçman University, Muğla, Türkiye*

---

**Volume: 1**

**Issue: 3**

**Year: 2024**

## **ORIGINAL ARTICLES**

---

Morphometric comparison of ruptured and non-ruptured intracranial aneurysms.....37-41

*Duman E, Özen Ö, Kesim Ç, Yıldırım E.*

Results and complications of percutaneous co-axial trans-thoracic biopsy in lung masses: our clinical experience.....42-45

*Özdemir A, Şahan MH.*

Evaluation of hip angles with magnetic resonance imaging in early stage femoral head osteonecrosis.....46-49

*Şahan MH, Mete D.*

Evaluation of stress levels in adult patients waiting for ultrasonography examination in radiology unit.....50-53

*Bekin Sarıkaya PZ, Tekeli Kunt A, Çolakoğlu G, et al.*

## **CASE REPORT**

---

Brain abscess mimicking an intracranial mass on radiologic examinations: a case report ..... 54-57

*Sevimoğlu Ö, Erdoğan AM, Özdemir A, et al.*

---