

e-ISSN: 3023-6487

JRM

Journal of
Radiology in **Medicine**

Volume: 2

Issue: 3

Year: 2025



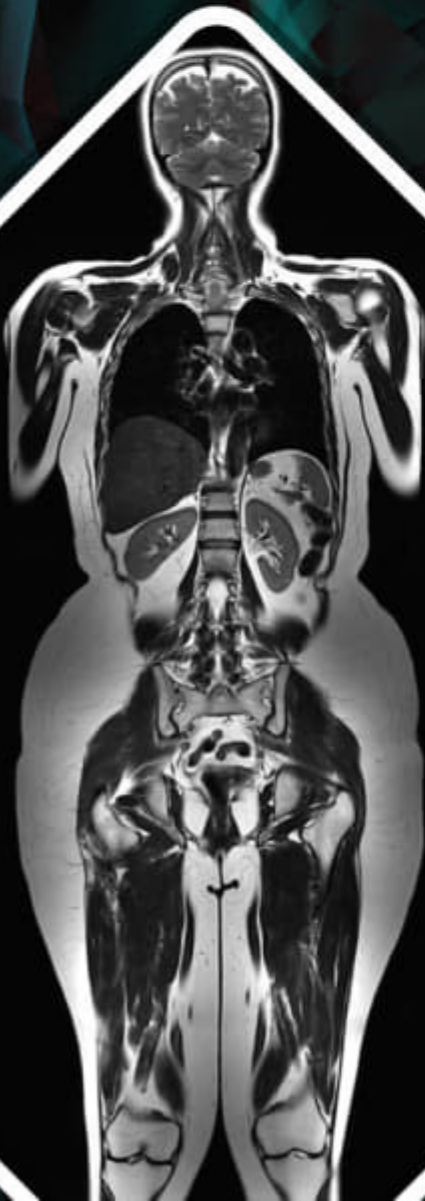

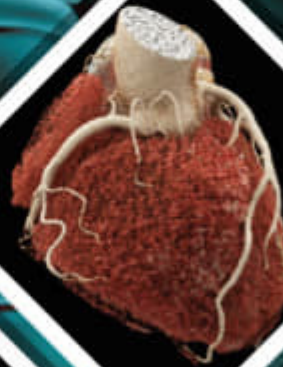

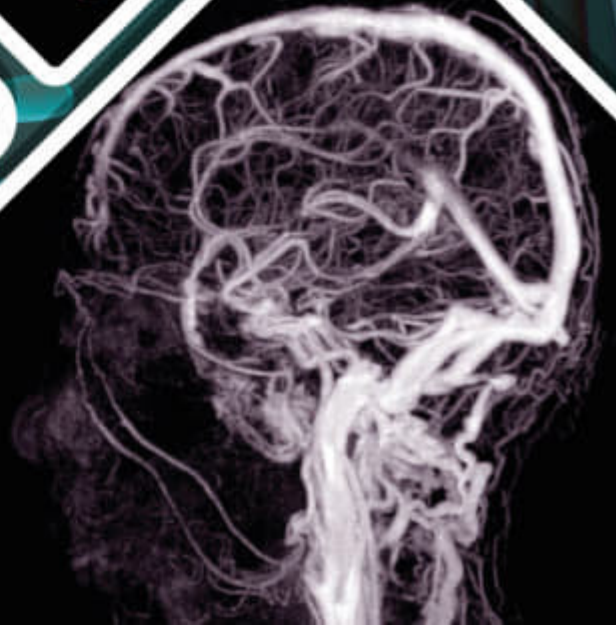

EDITORS-IN-CHIEF

Assoc. Prof. Adnan ÖZDEMİR

Department of Radiology, Faculty of Medicine, Kırıkkale University, Kırıkkale, Türkiye

Assoc. Prof. Mehmet Hamdi ŞAHAN

Department of Radiology, Faculty of Medicine, Gaziantep University, Gaziantep, Türkiye

EDITORIAL BOARD

Prof. Ayşegül ALTUNKESER

Department of Radiology, Konya City Hospital, Konya, Türkiye

Assoc. Prof. Çağrı DAMAR

Department of Pediatric Radiology, Ankara Bilkent City Hospital, Ankara, Türkiye

Assoc. Prof. Feride KURAL RAHATLI

Department of Radiology, Ankara Bilkent City Hospital, Ankara, Türkiye

Assoc. Prof. Hasan GÜNDOĞDU

Department of Radiology, Faculty of Medicine, Recep Tayyip Erdoğan University, Rize, Türkiye

Asst. Prof. Melih AKŞAMOĞLU

Department of Radiology, Faculty of Medicine, Gaziantep University, Gaziantep, Türkiye

Spec. Melih PEKCAN, MD

Department of Radiology, Dubai Hospital, Dubai, United Arab Emirates

Assoc. Prof. Mustafa KAYA

Department of Radiology, Faculty of Medicine, Balıkesir University, Balıkesir, Türkiye

Assoc. Prof. Pelin Zeynep BEKİN SARIKAYA

Department of Radiology, Faculty of Medicine, Kırıkkale University, Kırıkkale, Türkiye

Assoc. Prof. Serdar ARSLAN

Department of Radiology, Faculty of Medicine, İstanbul University-Cerrahpaşa, İstanbul, Türkiye

Prof. Veysel BURULDAY

Department of Radiology, Faculty of Medicine, İnönü University, Malatya, Türkiye

Assoc. Prof. Yunus YILMAZSOY

Department of Radiology, Faculty of Medicine, Bolu Abant İzzet Baysal University, Bolu, Türkiye

ENGLISH LANGUAGE EDITOR

Assoc. Prof. Mehmet ZENGİN

Department of Medical Pathology, Ankara Training and Research Hospital, University of Health Sciences, Ankara, Türkiye

STATISTICS EDITOR

Asst. Prof. Emrah DOĞAN

Department of Radiology, Hôpital Temara Rabat Maroc, Morocco

LAYOUT EDITOR

Hatice AKYIL

Biologist, MediHealth Academy Publishing, Ankara, Türkiye

Volume: 2

Issue: 3

Year: 2025

ORIGINAL ARTICLES

Morphological analysis of mental foramen; study of cone-beam computed tomography images.....43-48

Aydoğdu M, Ertaş G, Türkyılmaz A, Adışen ŞR, Adışen MZ.

Multidetector computed tomography findings and 3 dimensional volume measurement of intraluminal thrombus in abdominal aort aneurysms 49-52

Alkan M, Işıksalan Özbülül N.

CASE REPORT

Gallbladder duplication: rare congenital malformation of the gallbladder..... 53-54

Sağlık S.

LETTER TO THE EDITOR

Point-of-care ultrasound in orthopedics: a skill or a standard?..... 55-56

Baki H.

CLINICAL IMAGE

Pokémon ball sign in mature cystic teratoma of the ovary 57-58

Başpınar N, Atalar MH.
